

# 脳画像診断メモ

監修: 小林 祥泰

島根大学医学部 神経・血液・膠原病内科 教授



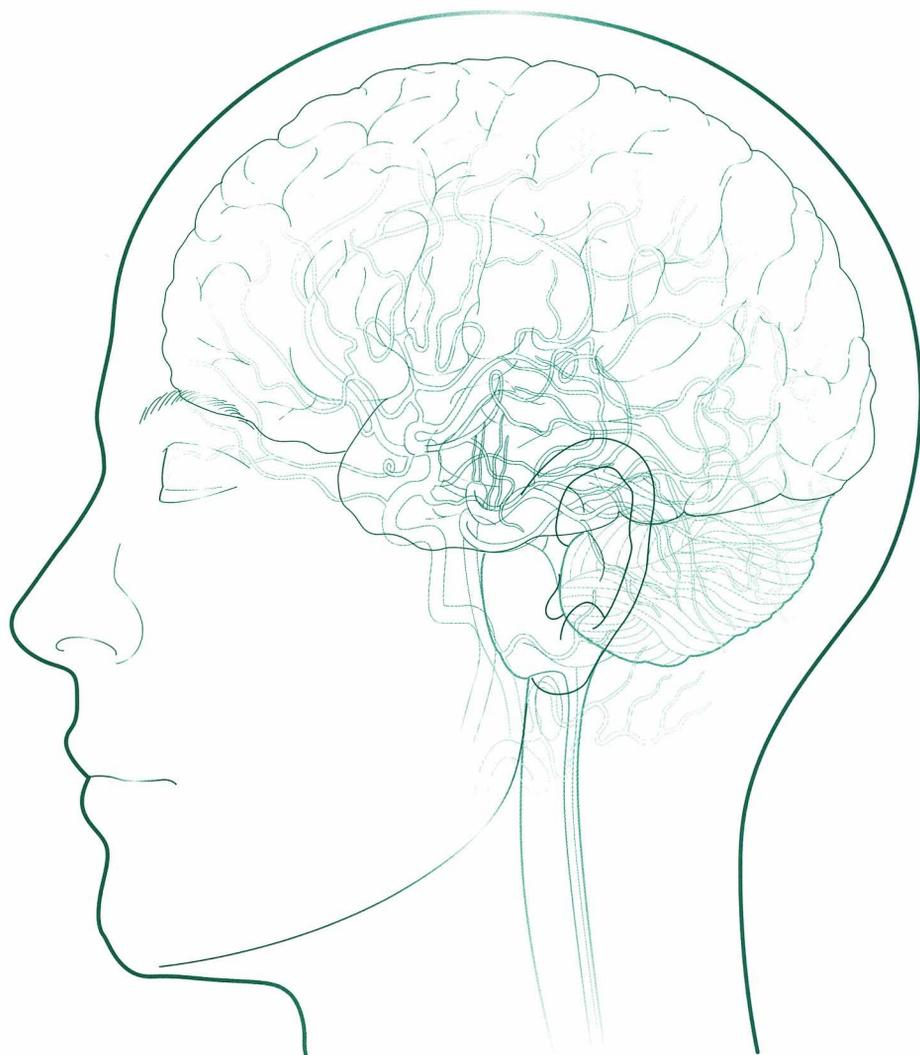

◎ 頭蓋内動脈



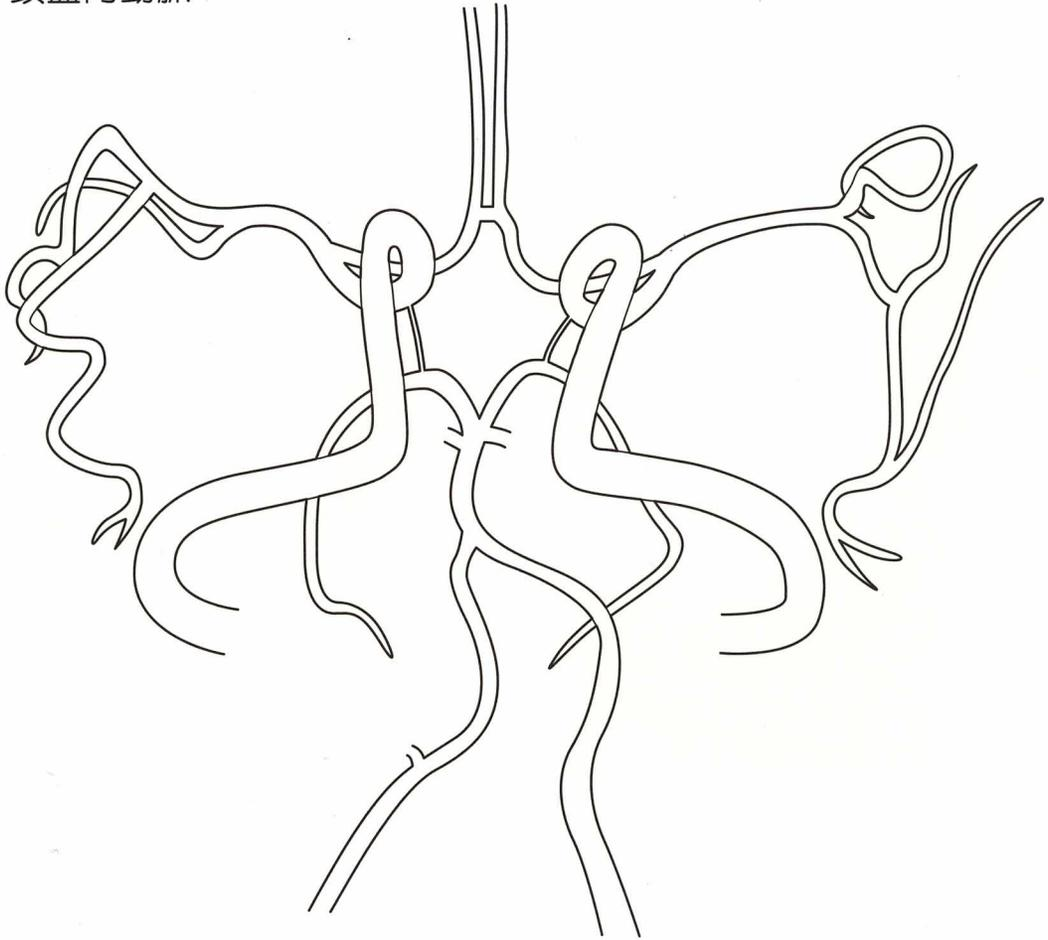

◎ 総頸動脈→内頸動脈・外頸動脈分岐部



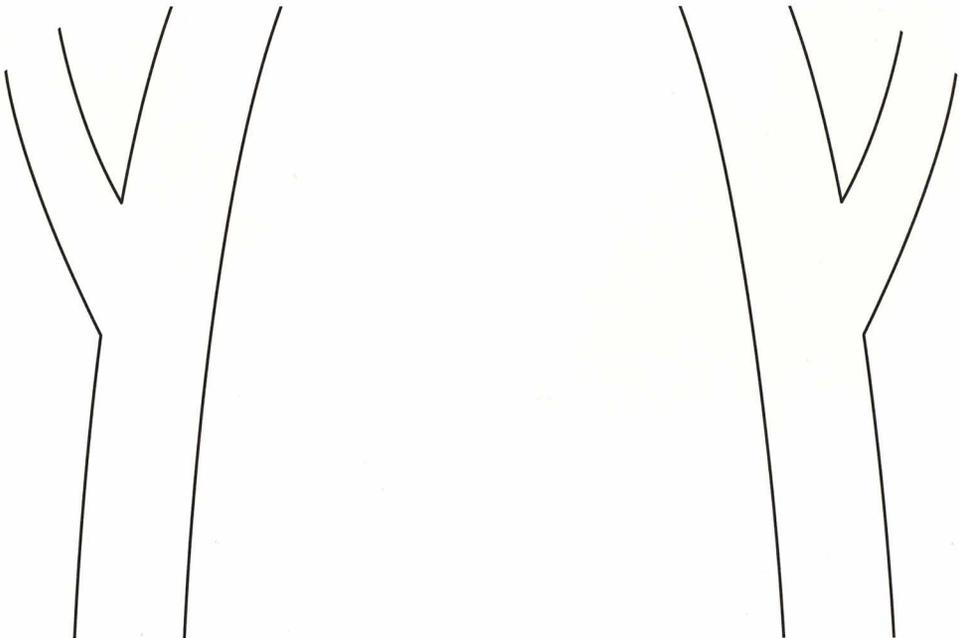

◎ 脑水平断面图



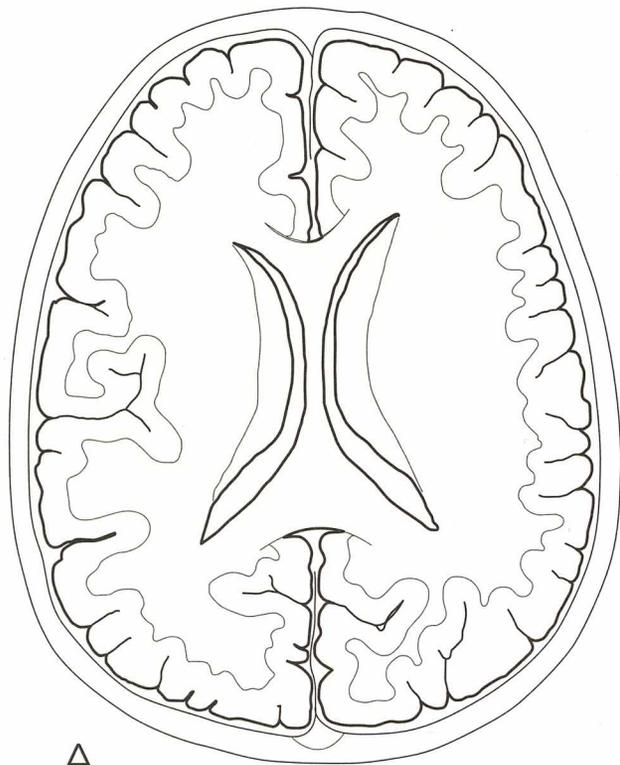

A



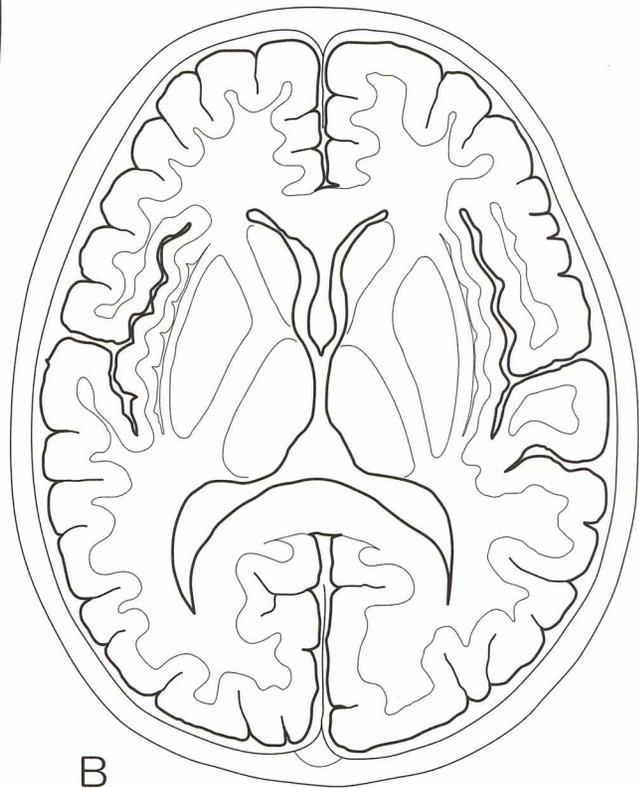

B



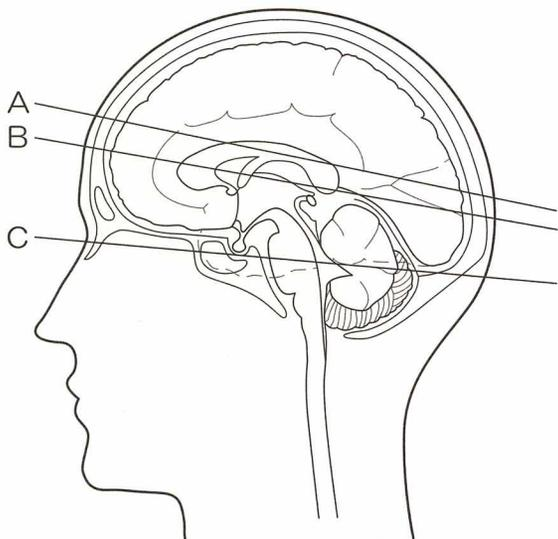

C